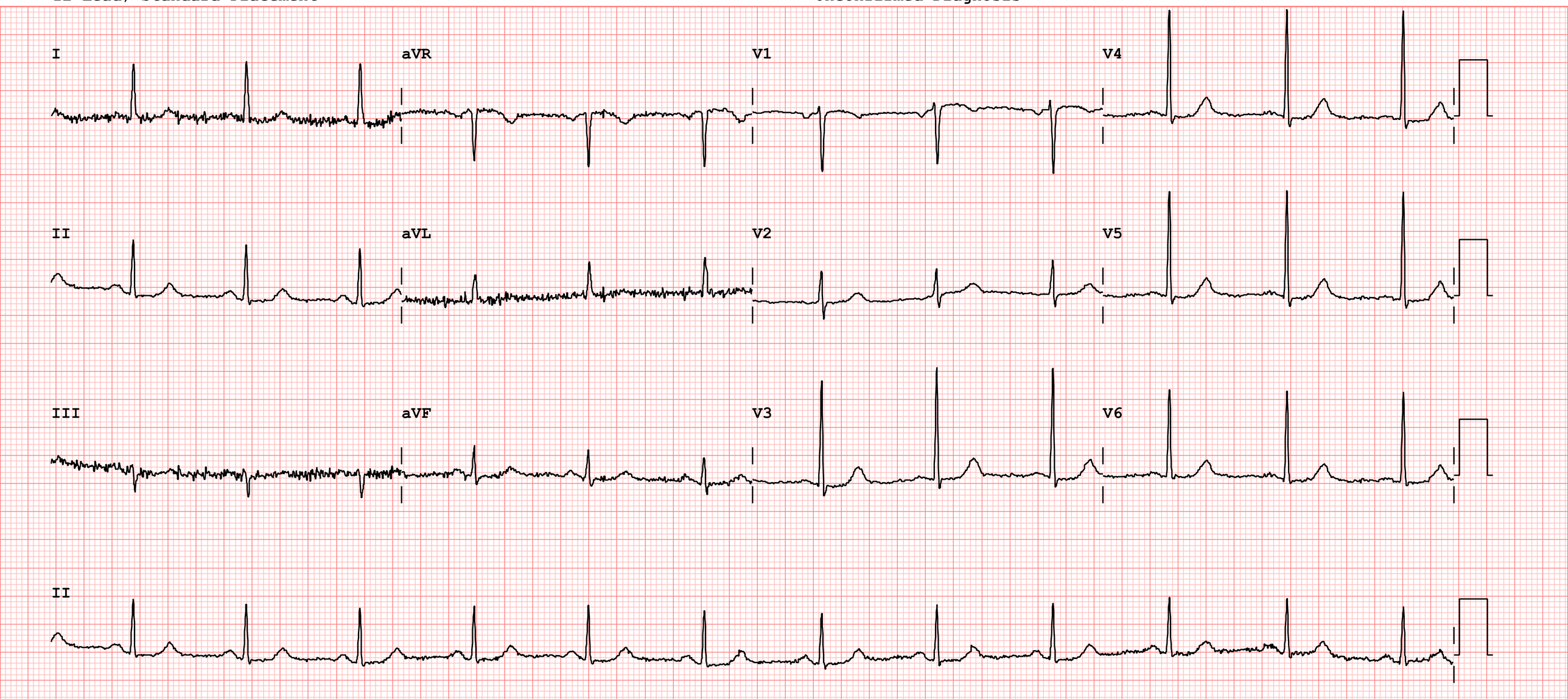
VOJJALA NARSAMMA 04/01/2024 11:04:22

70 Years Female SRINIVASA HEART CENTRE,HNK,WGL.

Rate	73	. SINUS RHYTHM.....normal P axis, V-rate 50- 99
RR	822	. PROBABLE LEFT ATRIAL ENLARGEMENT.....P >50mS, <-0.10mV V1
PR	144	. ABNORMAL R-WAVE PROGRESSION, EARLY TRANSITION.....QRS area>0 in V2
QRSD	78	
QT	373	
QTcB	411	
QTcF	398	
--AXIS--		
P	61	
QRS	20	
T	38	

- BORDERLINE ECG -

12 Lead; Standard Placement Unconfirmed Diagnosis



Device: Speed: 25 mm/sec Limb: 10 mm/mV Chest: 10.0 mm/mV F 60~ 0.15-150 Hz 100B CL P?